

NAME : AMBIKA PURI
REFD. BY : DR.AMIT KUMAR

AGE./ SEX: 40Y/F
DATE : 28/03/2024

USG WHOLE ABDOMEN

LIVER: *is normal in shape, size and shows slightly increased echotexture.* No obvious evidence of mass lesion is seen. The IHBR are not dilated. Portal vein and CBD are not dilated.

GALL BLADDER: *is minimally distended (patient not fasting). No pericholecystic fluid/ edema seen. Adv = scan in overnight fasting state.*

PANCREAS: *Pancreas is normal in size, shape and echotexture. No focal lesion seen.*

SPLEEN: *Spleen is normal in size, shape and echotexture. No focal lesion seen.*

KIDNEYS: *Right kidney appears normal in size, shape, echopattern. Pelvicalyceal system appears normal. No definite calculus/ hydronephrosis/ mass lesion seen. Cortical thickness is normal.*

*Left kidney appear normal in size, shape, echopattern.. No definite hydronephrosis/ mass lesion seen. Cortical thickness is normal. **An echogenic concretion measuring ~ 2.9 mm is seen in the middle calyx.***

URINARY BLADDER: *is distended and normal.. No vesicle calculus/ mass lesion seen. Wall thickness is normal.*

UTERUS (TAS) - *is normal in shape, size and echotexture. No focal lesion seen. ET- 10 mm. Bilateral ovaries are normal. No adnexal SOL seen.*

No obvious ascites or gross lymphadenopathy seen.

IMPRESSION:

- **Mild (grade I) fatty liver**
- **Left renal concretion**



CONSULTANT RADIOLOGIST
Dr R.Kumar
MD – RADIODIAGNOSIS

*To be correlated clinically & with other investigations.
Not for medico-legal purposes.*







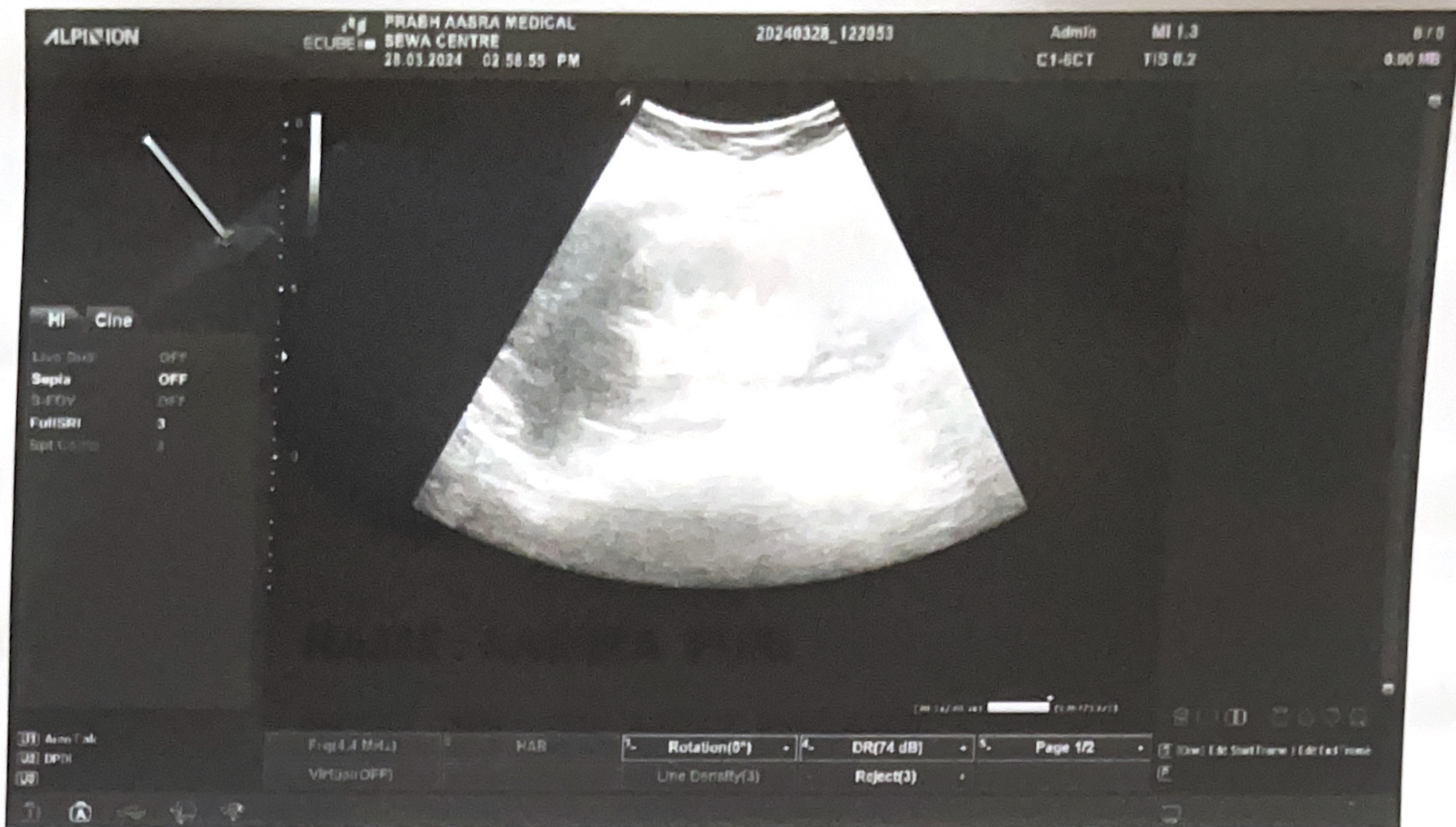

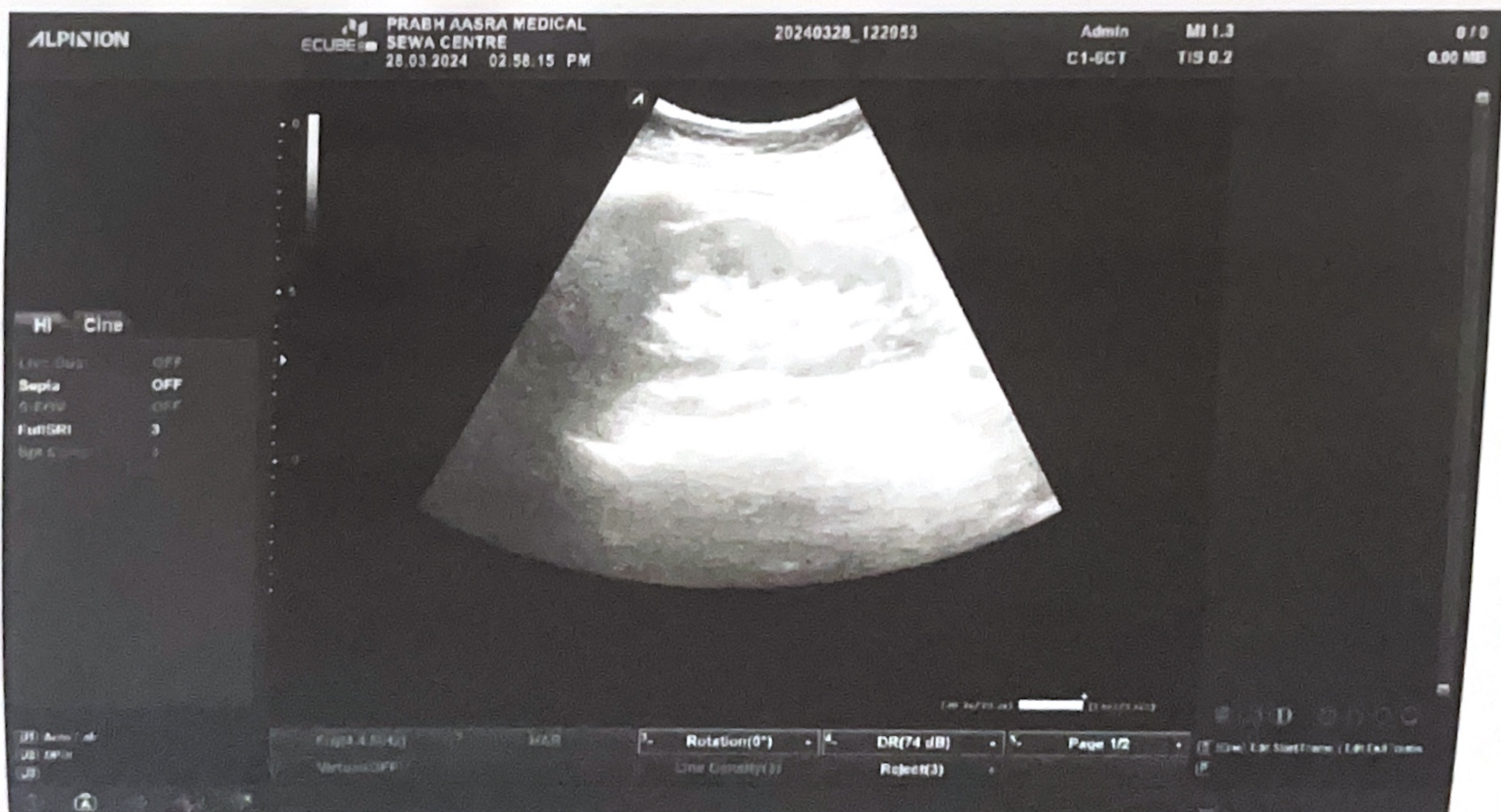

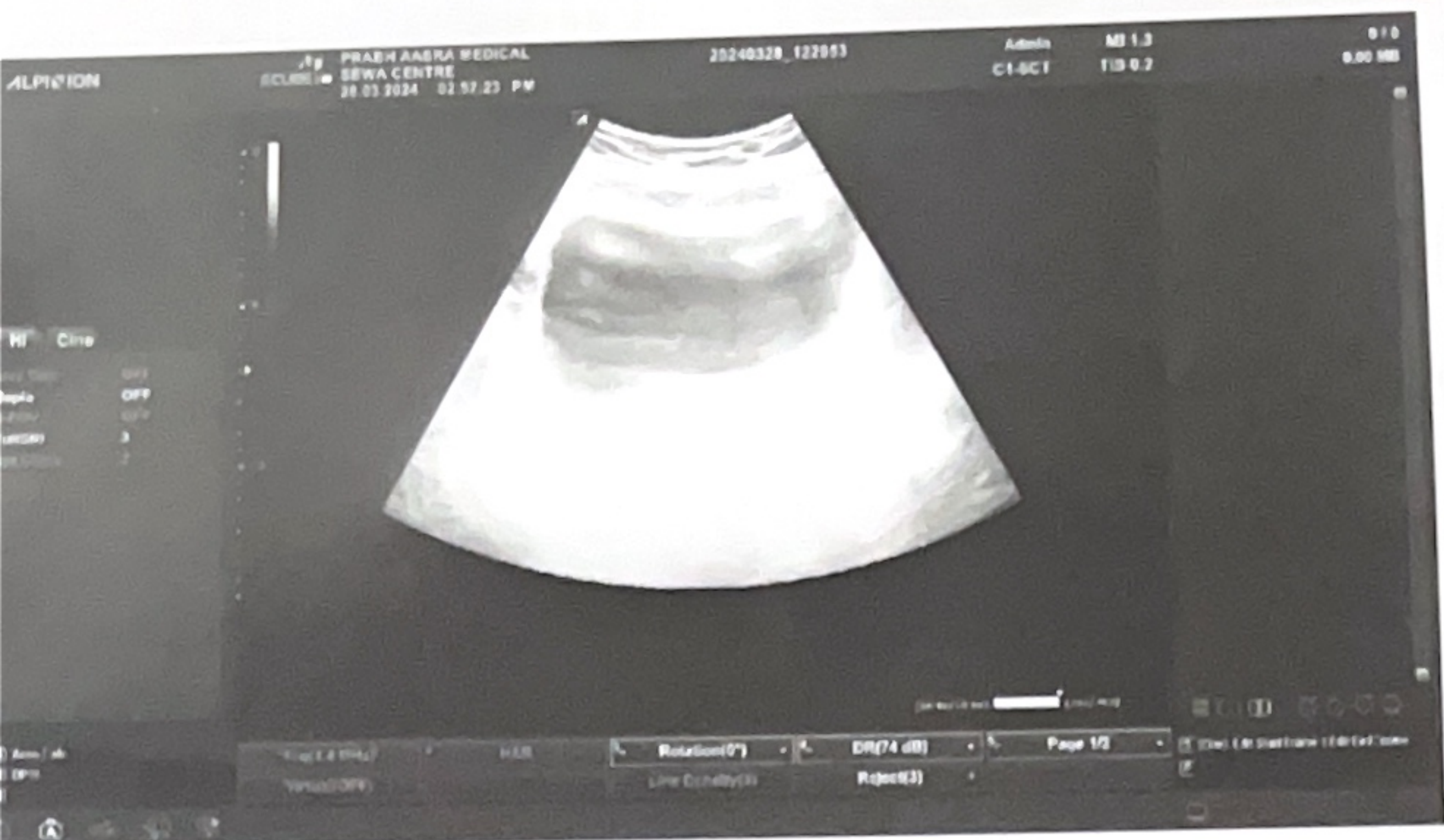

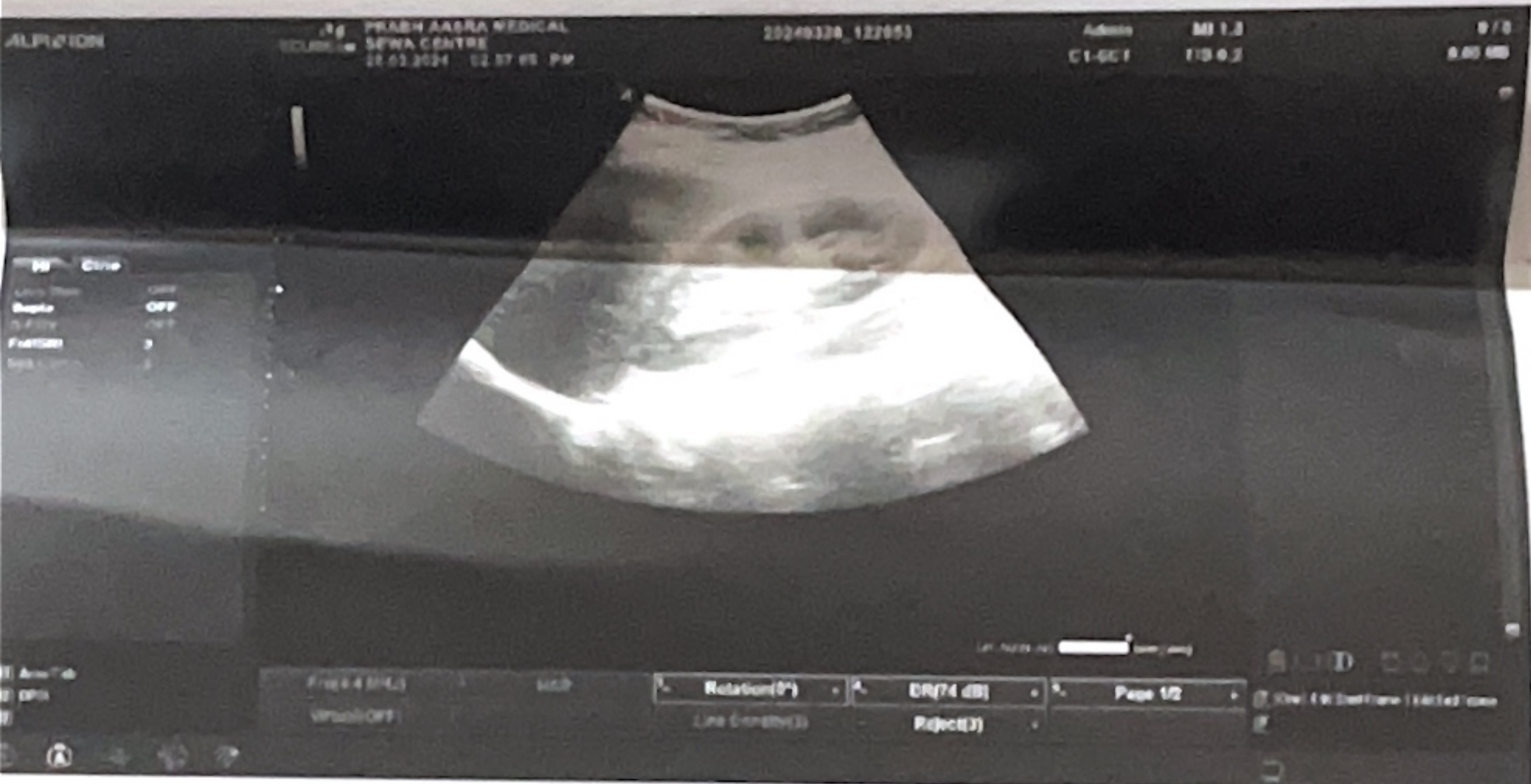

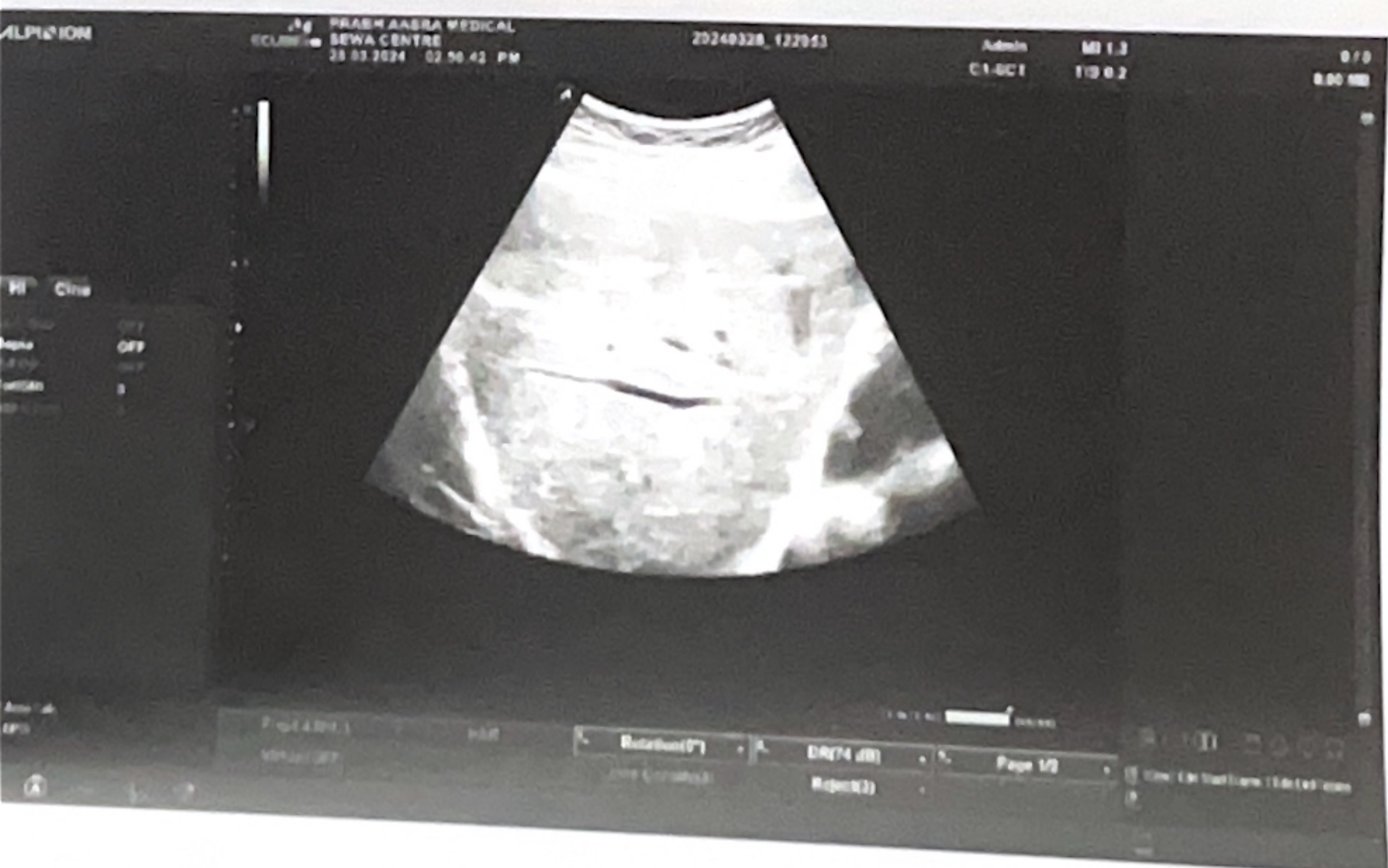

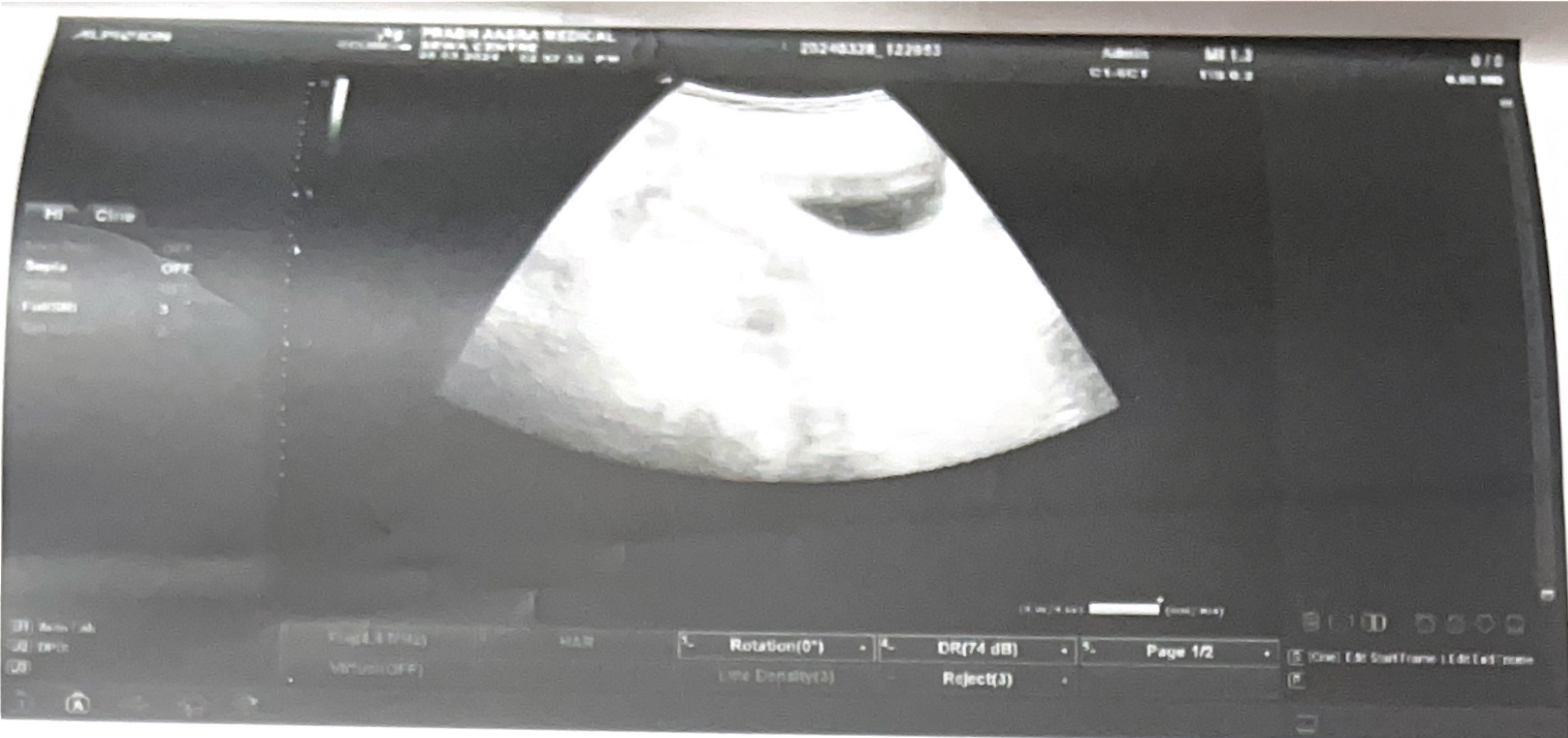

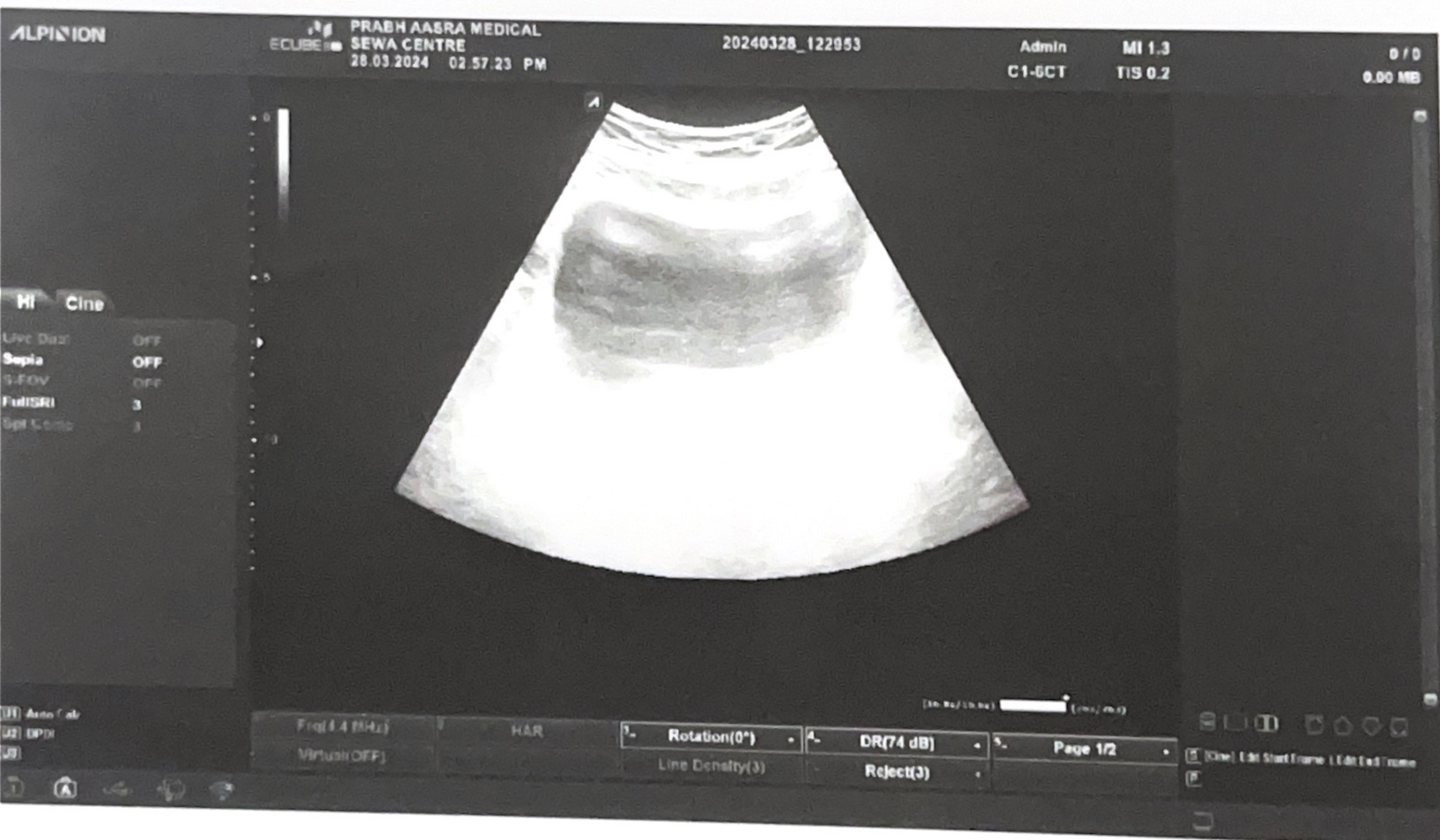

PRABH AASRA HOSPITAL

10 JAN 2024

PAID Rs. 20/-

SK

230

adv.

- UPT

- USA - pelms

T. modus. low Ad

X7d

oo oo oo

- Dsolin m Ad

o o o

PRABH AASRA HOSPITAL

10 JAN 2024

PAID Rs. 400/ 50 + 350

Tamga

UPI + CASH

T. Pantop D Day BD

Empty
Stomach

o o o

15/1/24

SK





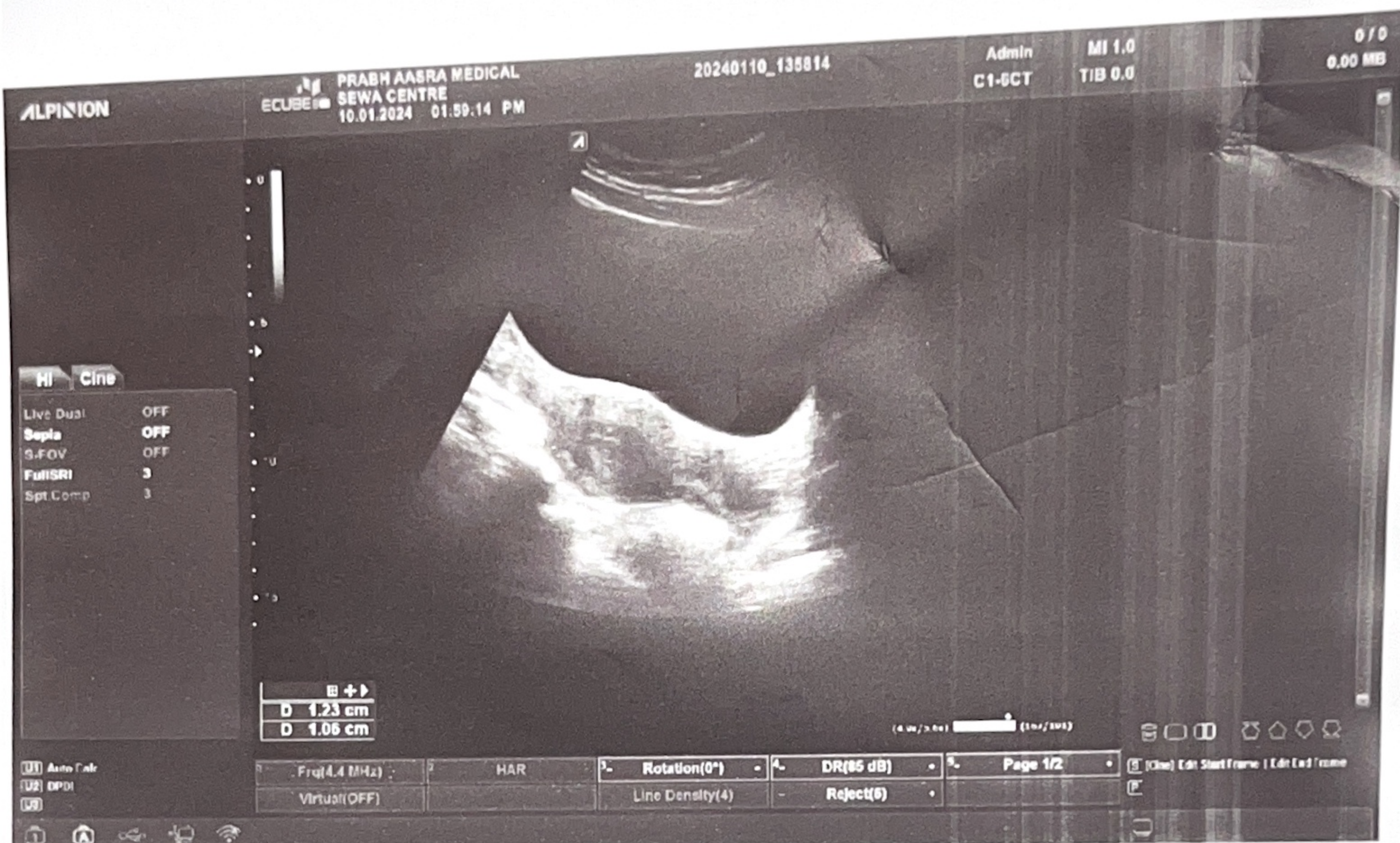

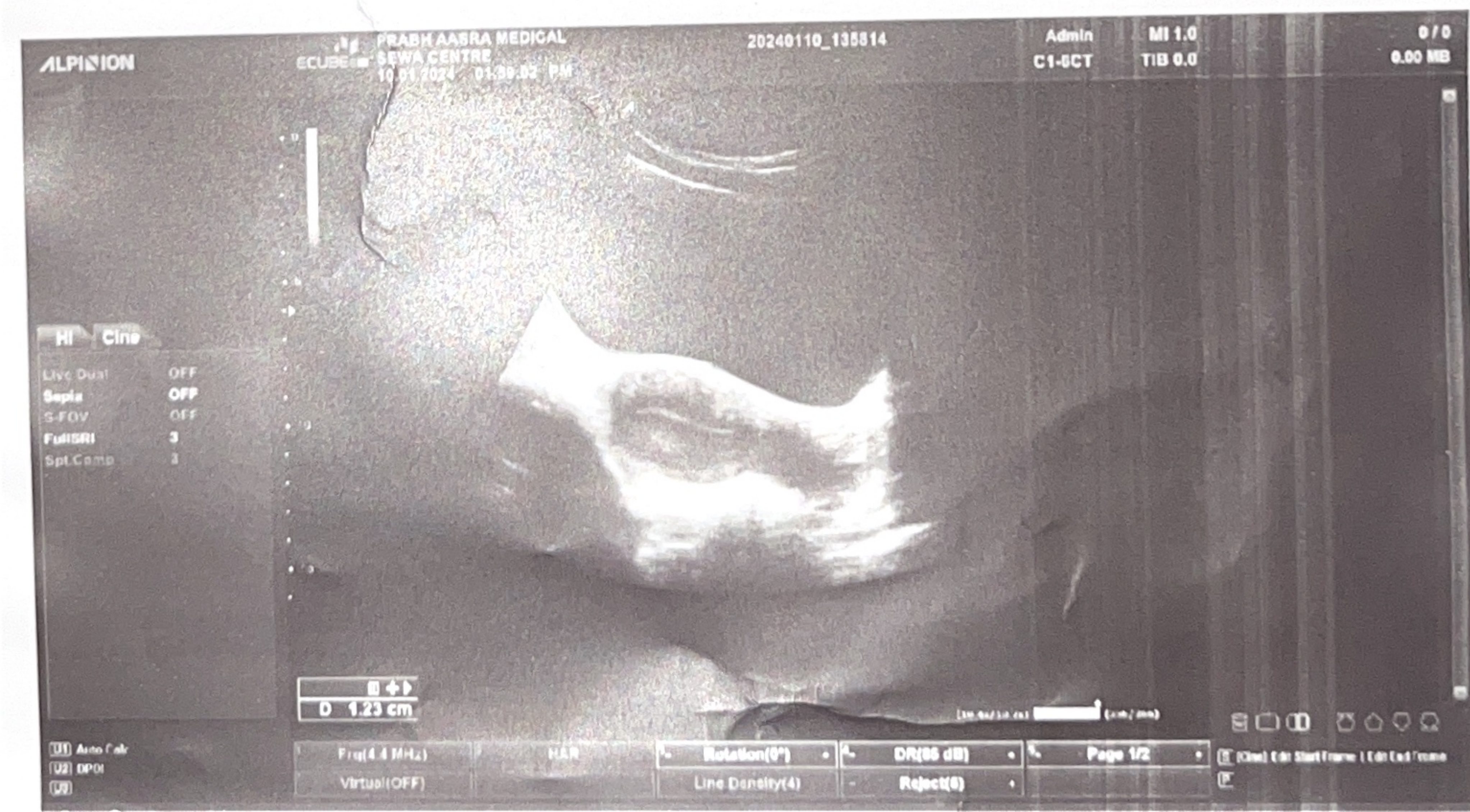

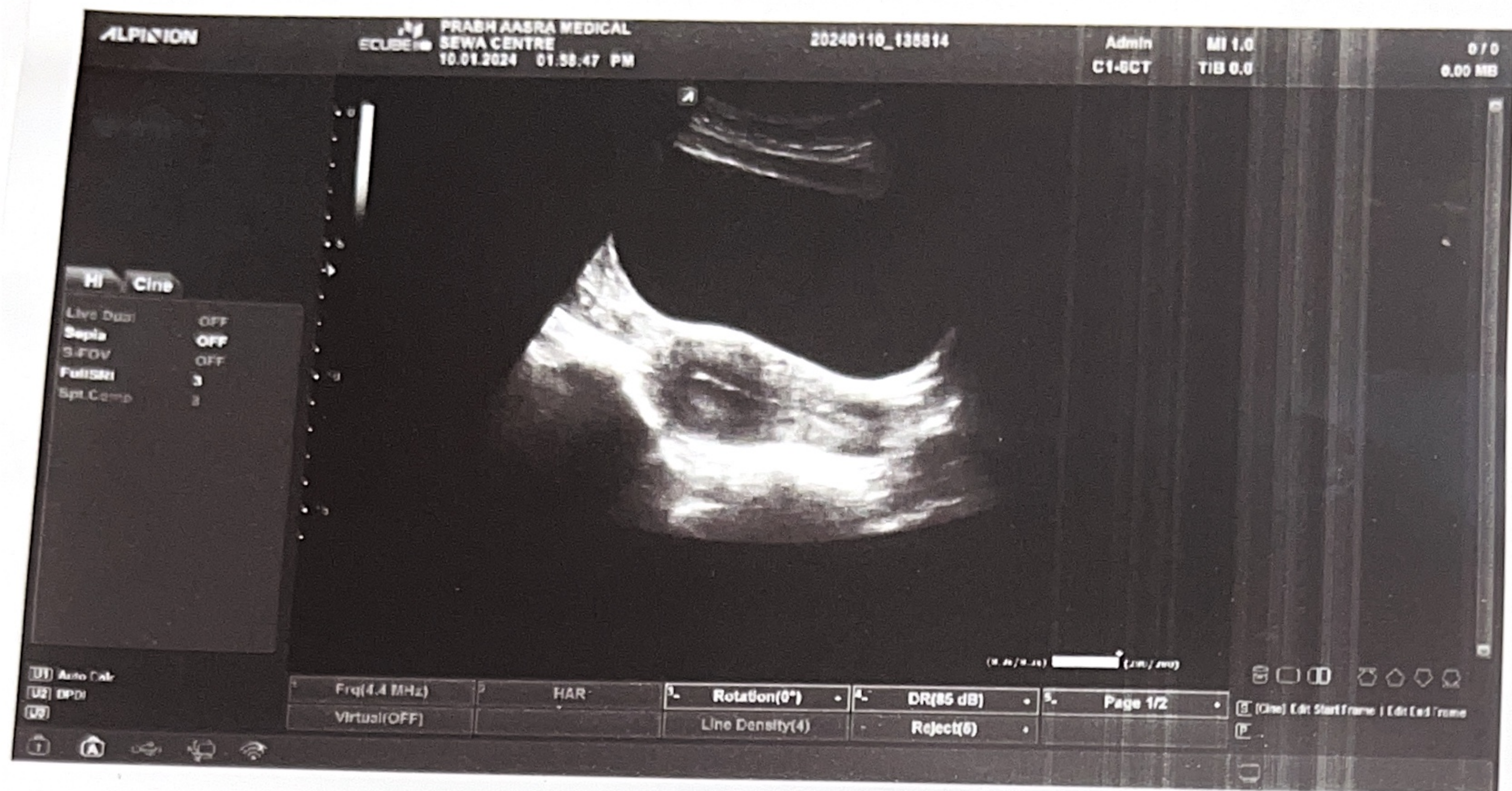

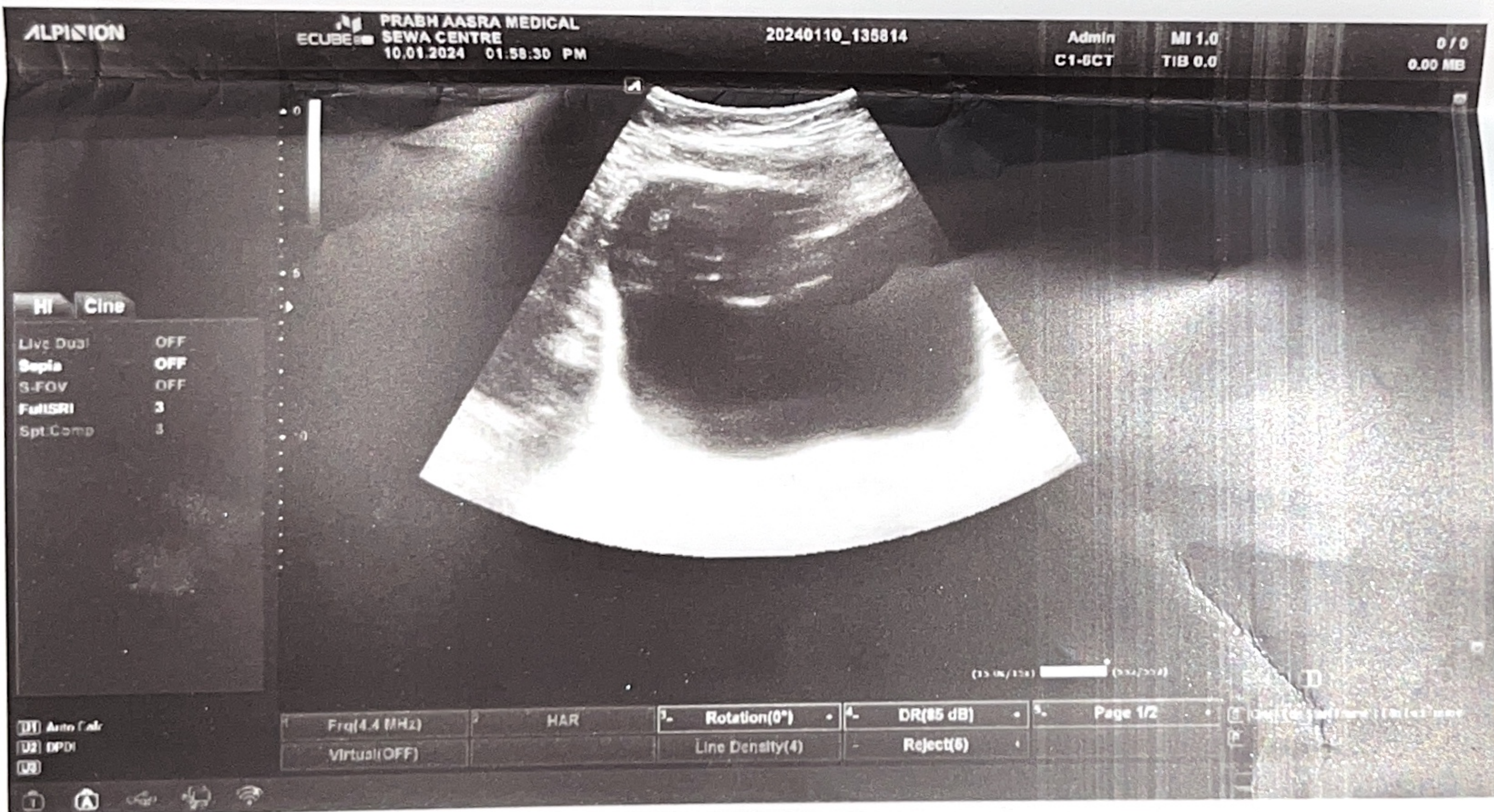

10.01.2024 02:01:25 PM

20240110_135814

Admin	MI 1.0
C1-6CT	T1B 0.0

C1-6CT

TIB 0.0

0.00 MB
0/0

Hi Cline

Live Dushi

Sophia

NO. 4-5

Full Story

Spil Corp

OFF

Only

OFF

2

6

田
十
一

D1 3.21 cm

D2 1.63 cm

D3 2.88 cm

Vol. 7.91 cm

D2 1.76 cm

D3 2.88 cm

Vol 9.46 cm

100

Auto Club

U2 DP-D1

Fig(4.4 MHz)

Virtuall(OFF)

1120

Colony (67)

DRUGS (131)

5.

Page 17

100

10

(11/10/11, 11) (10/10/11, 10)

2 [Oral] Edit Start Frame 1 (del of frame

NAME : AMBIKA

Refd by -DR.MONICA AGARWAL

AGE/SEX: 40Y/F

DATE :10/01/2024

USG PELVIS - TRANSABDOMINAL SCAN

URINARY BLADDER: is distended and normal. No calculus/ mass lesion seen . Wall thickness is normal.

UTERUS is normal in size, shape and shows a small well defined hypoechoic lesion measuring ~ 6 x 7 mm in the posterior wall in intramural location. ET 9 mm. Endometrium shows homogenous echotexture with smooth outline.

OVARIES - Bilateral ovaries are normal in shape, volume and echotexture. No adnexal SOL seen.

No fluid is seen in POD.

IMPRESSION: Very small uterine fibroid

Consultant Radiologist

Dr R Kumar

MD RADIODIAGNOSIS

RegnNo : 50329 PMC

To be correlated clinically & with other investigations.
Not for medico-legal purposes

Patient: AMBIKA

Patient ID: KU-A01-DDD2912

Referral Dr.: NA

Address: Kurali, Punjab, India

Mobile No: 8748802493

Sex: Female

Age: 40 Years

Visit ID: 202991

Date: 10-01-2024

Final Report

10-01-2024 12:42 PM

SPECIMEN DETAILS

Specimen	Barcode	Collected On	Collected At
Urine	240110000055	10-01-2024 12:31 PM	Prabh Aasra Charitab Medical Sewa Center
UPT			

Parameter	Method	Result	Unit	Biological Reference Interval
UPT	-	NEGATIVE		
END OF REPORT				



PRABH AASRA CHARITABLE MEDICAL SEWA CENTER

Village Chanalon, Kurali, Kharar, Distt- S.A.S. Nagar (Mohali), Punjab
Phone No. 0160-5002582, +91-8288034556, Email: info@prabhaasra.org, Web: www.prabhaasra.org

OPD SLIP

Patient Name : AMBIKA PURI
Department : Consultation
Referred By. :
Doctor Name : Dr. Amit Kumar
MBBS, MS SURGERY, FMAS
Patient Addr.: Kurali, Punjab, India

Unique ID No. :
Age/Gender: 40 Year(s)/Female
Mobile No. : 9855048849
Schedule Date : 28-03-2024
Visit No. : 225566



KU-A01-DDD8226

BP : 100/60 mm Hg.

Weight(KG) :

Temperature :

SpO2 : 99%

Pulse : 62 b/min

Treatment :

Chief Complaint :

for (17) ovarian cyst

Diagnosis :

At
USG Abd & Pelvis
CBC
Vit D3
S. Cr & U
800 + 400
Tax + USG
= 1200/-



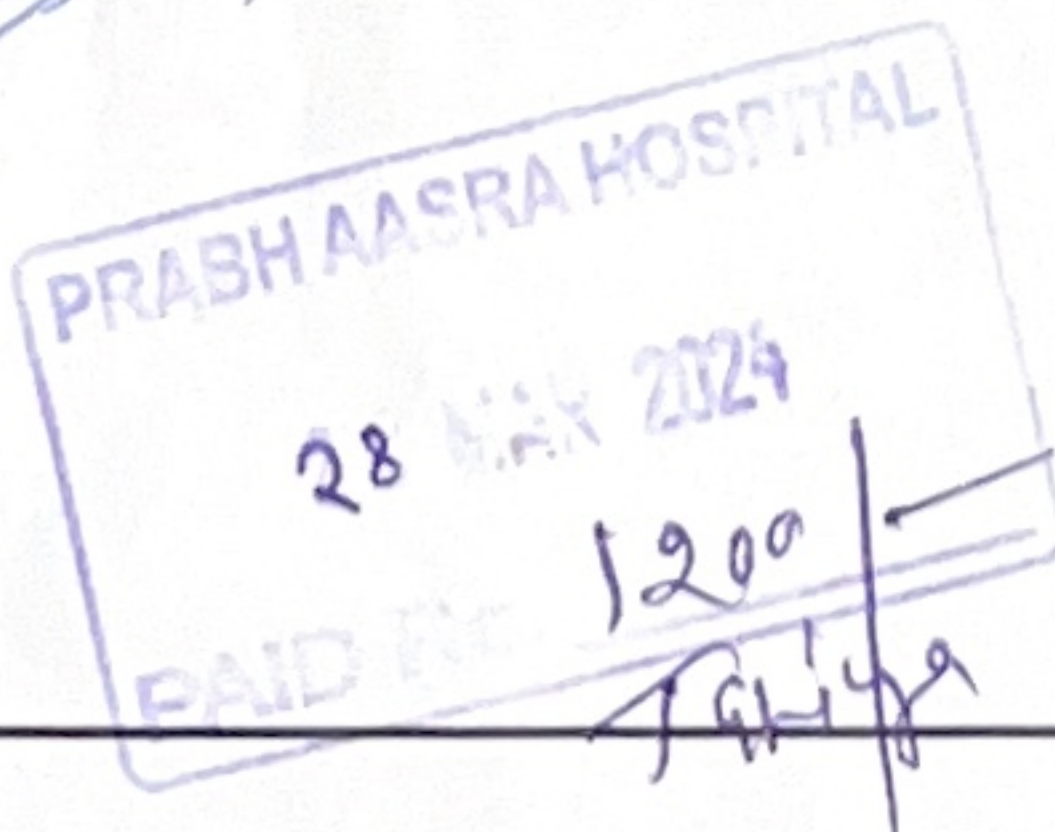

NOT FOR MEDICO LEGAL PURPOSES

UHID _____

BP 107/46 mmHg RR 20b/m Height 5'4 inch

PR 63b/min Temp 97.1 F Weight 71 kg

Allergies Yes/No No LMP -

CNS - Chest NG

CVS - Abdomen No

Vulnerability Yes/No

Chief Complaints

4/11/24 - base bleed

LMP: 3/1/24 → spotty till 6/1/24

Investigations

↓
BOL from 6 - 12/1/24

↓
Again BOL → 23/1/24 - white

now spotty P/V come

UPT 2
my

Provisional diagnosis/Diagnosis

Plu: MS

Pain Score

Plu: Moderate pain



0-No Pain



1-2 Mild



3-4 Moderate



5-6 Hurts Little More



7-8 Severe



9-10 Worst Pain Imaginable